

Common Bone Names



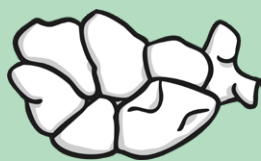

carpals



clavicle



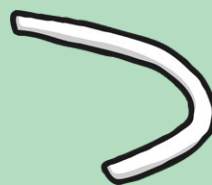

costal



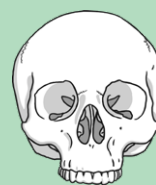

cranium



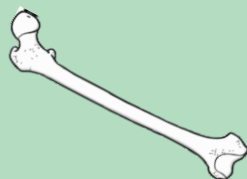

femur



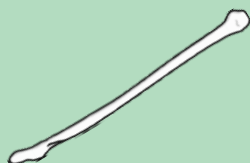

fibula



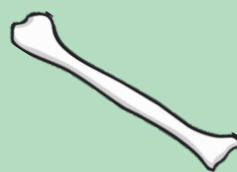

humerus



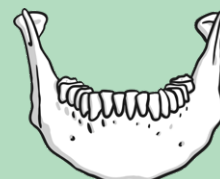

mandible



metacarpals



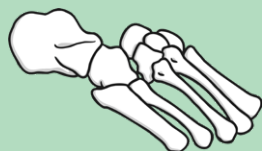

metatarsals



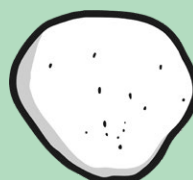

patella



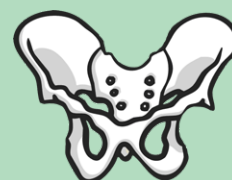

pelvis



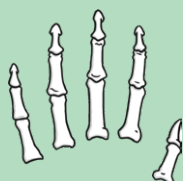

phalanges (hand)



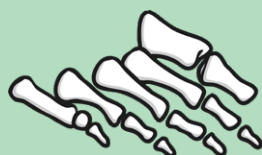

phalanges (feet)



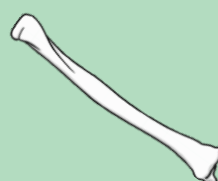

radius



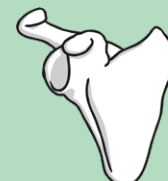

scapula



sternum



talus



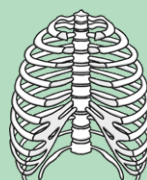

thoracic cage



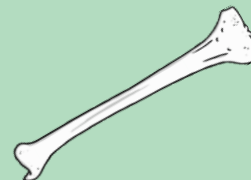

tibia



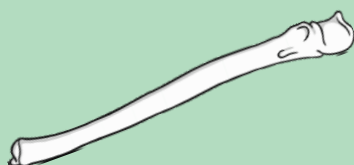

ulna



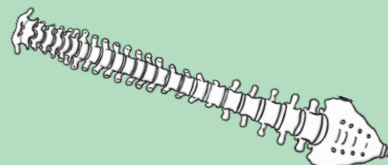

vertebral column



visit [twinkl.com](https://www.twinkl.com)